

Asian Journal of Case Reports in Surgery

1(2): 37-41, 2018; Article no.AJCRS.43483

Giant Right Liver Haemangioma Associated with Kasabach-Merritt Syndrome in an Adult Patient

Abdelkader Boukerrouche^{1*}

¹Department of Digestive Surgery, Hospital of Beni-Messous, University of Algiers, Algiers, Algeria.

Author's contribution

The sole author designed, analysed, interpreted and prepared the manuscript.

Article Information

DOI: 10.9734/AJCRS/2018/43483

Editor(s)

(1) Dr. Luis Ricardo Martinhao Souto, Assistant Professor, Surgery Division, School of Medical Sciences, Universidade de Marília (UNIMAR), Sao Paulo State, Brazil.

Reviewers:

(1) Gendong Tian, Qianfoshan Hospital, Shandong University, China.
(2) Elpis Mantadakis, University of Thrace Faculty of Medicine, Greece.
(3) Wagih Mommtaz Ghannam, Mansoura University, Egypt.
Complete Peer review History: http://www.sciencedomain.org/review-history/27789

Case Report

Received 23 July 2018 Accepted 03 December 2018 Published 16 December 2018

ABSTRACT

Introduction: Liver haemangiomas are often asymptomatic and diagnosed incidentally. Kasabach-Merritt syndrome (KMS) or consumptive coagulopathy is a rare but life-threatening complication of liver haemangioma occurring during observation. Surgery is an appropriate treatment option in such condition and coagulation usually returns to normal after surgical excision. We herein report a case of giant right liver haemangioma with Kasabach-Merritt syndrome treated surgically with literature review

Case Presentation: A 36 -year old woman with a giant liver haemangioma (20 cm) discovered three years ago, who presented to emergency department for pallor and fatigability and no abnormalities were found on physical examination. After excluding haematologic diseases, a Kasabach-Merritt syndrome associated with giant liver haemangioma had been retained. Coagulation disorders returned to normal after successful surgical resection of the lesion by performing a right hepatectomy.

Conclusion: Resection is an appropriate and effective surgical procedure to treat giant liver haemangioma associated with Kasabach-Merritt syndrome.

Keywords: Giant liver haemangioma; consumptive coagulopathy; surgical resection.

*Corresponding author: E-mail: aboukerrouche@yahoo.com, aboukerrouch@yahoo.com;

1. INTRODUCTION

Haemangiomas are the most common benign tumour of the liver. Most liver haemangiomas are asymptomatic, small (< 4 cm) and diagnosed incidentally [1]. A liver haemangioma is a qualified giant when it has a diameter greater than 10 cm. Asymptomatic liver haemangioma is managed conservatively. However symptomatic or complicated lesion justified the surgical management [2,3]. Kasabach-Merritt syndrome is a rare complication of liver haemangioma and presents as haemolytic thrombocytopenia, prolonged prothrombin time, and hypofibrinogenemia. Surgical treatment is an appropriate therapeutic option for such condition and coagulation usually returns to normal after surgical removal. We report a case of giant right liver haemangioma associated with Kasabach-Merritt syndrome treated surgically with literature review.

2. CASE PRESENTATION

A 36 -year old woman presented to an emergency department for pallor and fatigability. A giant liver haemangioma was discovered incidentally during pregnancy three years ago was managed conservatively. admission, the patient was pale but not icteric and no abnormalities were found on the physical examination. Laboratory testing revealed that blood count and liver function tests results were WBC: 2.99. 10⁹ /L (4.0–10.010⁹ /L), Haemoglobin: 8.2 g/L (115-150 g/L), Platelets: 80.000/mm³ (110–320.) ALT: 18 m/L (0–40 m/L), AST: 21 m/L (0-42 m/L), ALP: 56 m/L (40-150), GGT: 35 m/L (0-52 m/L), TB: 9.7 mmol/L (5.0-21.0 mmol/L), DB: 4.8 mmol/L (0.0-7.0 mmol/L), Fibrinogen :1.83, g/L (2.00-4.00, g/L, INR: 1.54 (0.85-1.50), Prothrombin time: 18,2 sec (11-15). Hepatitis B virus and hepatitis C virus markers were negative, and α-fetoprotein level was 8 ng/dL (0-10 ng/dL).

As showed on Computed Tomography Scan, the lesion occupied almost all liver segments 5, 6, 7 and 8 and measuring approximately 20 x 12 x 8 cm without vessel compression (Fig. 1). After excluding haematologic diseases such as haemolytic anaemia, haemolytic uremic syndrome, systemic inflammatory response syndrome and basing on laboratory results, a Kasabach-Merritt syndrome associated with giant liver haemangioma had been retained.

The haematologic abnormalities had been corrected before surgery by using packed red

blood cell, platelet concentrate and fresh frozen plasma. The operative exploration found a huge reddish pink tumour with thin walls and occupying almost all the right hemiliver. The intra-operative decision was to perform a right hepatectomy. The right liver portal vein ant artery was clamped after liver helium dissection (Fig. 2) and parenchymal transection was performed using an ultrasonic dissection device. The tumor was dissected away from the the inferior vena cava (IVC) after exposure of the antero-medial surface of the IVC and ligation of several short hepatic veins. The right hepatic vein, the right portal vein and artery were the last vascular elements to be divided. The tumor had a length of 20 cm approximately (Fig. 3). The patient developed a right bloody pleural effusion which was resolved after thoracic drainage maintained during five days. Histological examination of operative specimen revealed a cavernous haemangioma. The coagulation and haematologic abnormalities returned to a normal value 3 weeks after surgery (Table 1).

3. DISCUSSION

Haemangiomas are one of the most common benign tumours of liver. According to their size, hepatic haemangiomas are classified into 3 types: small (<5 cm), large (5-10 cm), and giant (>10 cm). Observation is justified in asymptomatic lesion and surgery is indicated in the presence of complications [4]. Consumptive coagulopathy or Kasabach-Merritt syndrome (KMS), described firstly by Kasabach and Merritt in 1940, is a rare and severe coagulation disorder associated with vascular malformations [5]. The Kasabach-Merritt syndrome is characterised by thrombocytopenia, haemolytic anaemia. and consumptive coagulopathy [6].

Surgical management remains an effective and curative treatment for complicated symptomatic liver haemangioma [7]. Our patient underwent a right hepatic liver resection using a hanging manoeuvre to avoid difficulties and minimise the risk of bleeding during liver mobilisation. Transfusion of three units of red blood cells was required because of preexistent anaemia and operative blood loss (300 ml). Risk of operative bleeding is likely to be more related haemangioma size (> 20 cm) Compression of major vessels surrounding the lesion may expose to high risk of uncontrolled severe bleeding and blood loss during operation. So, cell saver system is highly recommended to decrease blood transfusion rate in these patients.

Table 1. Per and postoperative results of blood tests

Parameter	Preoperative value	Postoperative value (3 weeks)	Postoperative value (6 weeks)
WBC	2.99. 10 ⁹ /L (4.0–10.010 ⁹ /L)	4.30. 10 ⁹ /L	6.80. 10 ⁹ /L
Hemoglobin	8.2 g/L (115–150 g/L)	11.3 g/L	13.2 g/L
Platelets	80.000/mm ³ (110–320.)	130.000/mm ³	240.000/mm ³
Fibrinogen	1.83, g/L (2.00-4.00, g/L	2.13, g/L	3.22, g/L
INR	1.54 (0.85–1.50)	1.35	1.10
Prothrombin time	18,2 sec (11–15).	15,1 sec	12,3 sec

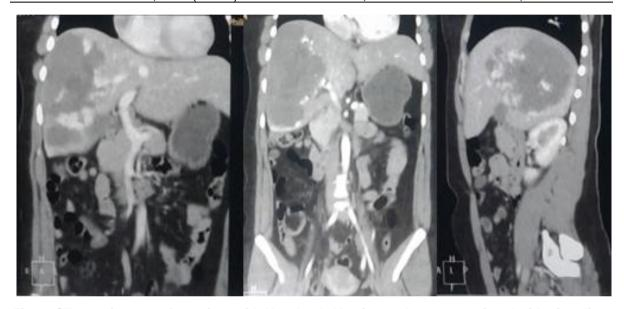

Fig. 1. CT scan images of a patient with Kasabach-Merritt syndrome associated with giant liver hemangioma

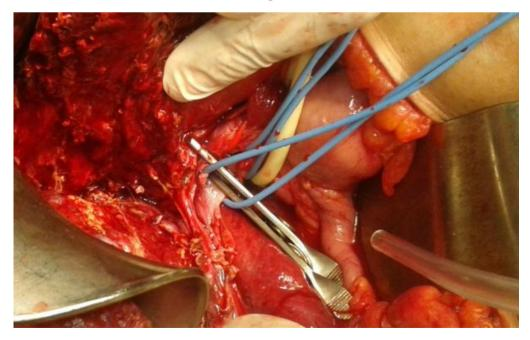

Fig. 2. Intraoperative view of clamped right portal vein and right hepatic artery

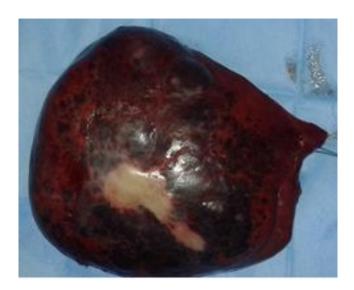

Fig. 3. Resected hemangioma

The liver resection procedure is more likely recommended to remove liver haemangioma associated with KMS because haemangioma often has an extremely greater size (>20cm) making liver mobilisation more difficult with high risk of bleeding. So preligation of both artery and portal vein decreases lesion size, facilitates liver mobilisation and thus reduces risk of bleeding. In addition, an extremely giant haemangioma can occupy entirely a hemiliver or more and performing anatomic liver resection will not lead to a substantial loss of healthy liver parenchyma. Although surgery remains the radical treatment of liver haemangioma, other therapeutic options including transcatheter arterial embolisation (TAE) and radiofrequency ablation can especially be considered in patients with high surgical risk [8-10]. These therapies can be performed prior to surgery in order to reduce the tumour size of the extremely giant lesion [8-10]. As reported, liver transplantation had the same effects as surgery in the treatment of Kasabach- Merritt syndrome associated with liver haemangioma [11,12]. However, liver donor is rare, and patient needs to take an immunosuppressive treatment for a longterm period after transplantation. Since oral propanolol have been used to treat hepatic haemangioma and it was largely used in combination with steroids in infant [13,14]. As demonstrated by published study results, efficacy and safety of this therapy as a first treatment, had an positive impact on changing the classical therapeutic indications particularly in the diffuse hepatic lesion (type 3) by obviating liver transplantation for many of these patients [14,15]. Therefore, the usage of propanolol alone or in combination with steroids as first treatment

line in infantile liver haemangioma resulted in decreasing the indications of surgical treatment options. On other hand and in adult patient, propranolol has been used as a first therapeutic option for liver haemangioma in selective few patients with good results. However randomised prospective studies are highly recommended to evaluate the results and clarify the appropriate use of this agent in such condition [16,17].

4. CONCLUSION

In summary, Kasabach-Merritt syndrome is an uncommon complication of liver haemangioma occurred in adult patient. Surgery is an effective therapeutic option and haematological abnormalities and coagulation disorders returned to normal values after surgical resection. In such condition; liver anatomic resection is a safer surgical procedure.

CONSENT AND ETHICAL APPROVAL

As per university standard guideline participant consent and ethical approval has been collected and preserved by the authors.

COMPETING INTERESTS

Author has declared that no competing interests exist.

REFERENCES

1. Choi BY, Nguyen MH. The diagnosis andmanagement of benign hepatic tumors. J Clin Gastroenterol. 2005;39:401–12.

- Hoekstra LT, Bieze M, Erdogan D, Roelofs JJTH, Beuers UHW, van Gulik TM. Management of giant liver hemangiomas: An update. Expert Rev Gastroenterol Hepatol. 2013;7:263.
- 3. Toro A, Mahfouz A-E, Ardiri A, et al. What is changing in indications and treatment of hepatic hemangiomas: A review. Ann Hepatol. 2014;13:327.
- Weimann A, Ringe B, Klempnauer J, Lamesch P, Gratz KF, Prokop M, Maschek H, Tusch G, Pichlmayr R. Benign liver tumors: Differential diagnosis and indications for surgery. World J Surg. 1997;21:983-990.
- 5. Kasabach HH, Merritt KK. Capillary hemangioma with extensive purpura. Am J Dis. 1940;59:1063-1070.
- 6. Aslan A, Meyer ZuVilsendorf A, Kleine M, Bredt M, Bektas H. Adult Kasabach-merritt syndrome due to hepatic giant hemangioma. Case Rep Gastroenterol. 2009;3:306-312.
- 7. Oak CY, Jun CH, Cho EA, et al. Hepatic hemangioma with Kasabach-Merritt syndrome in an adult patient. Korean J Gastroenterol. 2016;67:220–3.
- Seo HI, Jo HJ, Sim MS, et al. Right trisegmentectomy with thoracoabdominal approach after transarterial embolization for giant hepatic hemangioma. World J Gastroenterol. 2009;15:3437–3439.
- 9. Zhou JX, Huang JW, Wu H, Zeng Y. Successful liver resection in a giant hemangioma with intestinal obstruction after embolization. World J Gastroenterol. 2013;19:2974.
- Gao J, Ke S, Ding X, Zhou Y, Qian X, Sun W. Radiofrequency ablation for large hepatic hemangiomas: Initial experience and lessons. Surgery. 2013;153:78.

- Hochwald SN, Blumgart LH. Giant hepatic hemangioma with Kasabach-Merritt syndrome: Is the appropriate treatment enucleation or liver transplantation? HPB Surg. 2000;11:413-419.
- 12. Meguro M, Soejima Y, Taketomi A, et al. Living donor liver transplantation in a patient with giant hepatic hemangioma complicated by Kasabach-Merritt syndrome: Report of a case. Surg Today. 2008;38:463-468.
- Aly MM, Hamza AF, Abdel Kader HM, Saafan H, Ghazy MS, Ragabl A. Therapeutic superiority of combined propranolol with short steroids course over propranolol monotherapy in infantile hemangioma. Eur J Pediatr. 2015;174(11): 1503-1509.
- Shah SD, Baselga E, McCuaig C, et al. Rebound growth of infantile hemangiomas after propranolol therapy. Pediatrics. 2016;137(4). DOI: 10.1542/peds.2015-1754
- Sarıalioğlu F, Erbay A, Demir S. Response of infantile hepatic hemangioma to propranolol resistant to high-dose methylprednisolone and interferon-α therapy. Pediatr Blood Cancer. 2010;55(7): 1433-1434.
- Mazereeuw-Hautier J, Hoeger PH, Benlahrech S, et al. Efficacy of propranolol in hepatic infantile hemangiomas with diffuse neonatal hemangiomatosis. J Pediatr. 2010;157:340–342.
- Amal Mhanna, Wayne H. Franklin, Anthony J. Mancini. Hepatic infantile hemangiomas treated with oral propranolol—a case series. Pediatric Dermatology. 2011;28(1):39–45.

© 2018 Boukerrouche; This is an Open Access article distributed under the terms of the Creative Commons Attribution License (http://creativecommons.org/licenses/by/4.0), which permits unrestricted use, distribution, and reproduction in any medium, provided the original work is properly cited.

Peer-review history:
The peer review history for this paper can be accessed here:
http://www.sciencedomain.org/review-history/27789